

International Journal of Basic and Clinical Studies (IJBCS) 2013;2(2): 108-111 Goya C et al.

Gastroduodenal intussusception secondary to gastric signet ring cell carcinoma: a case report and review of the literature

<u>Cemil Goya¹</u>, Cihad Hamidi¹, Mehmet Guli Cetincakmak¹, Salih Hattapoglu¹, Memik Teke¹

¹ Dicle University, Medical Faculty, Radiology Department, Diyarbakir, Turkey

Corresponding Author: Assist. Prof. Cemil Goya Dicle University Medical Faculty, Radiology Department, Diyarbakir, Turkey, Tel: 412 2488001

The presentation of this case arises from gastroduodenal the rareness of invagination (GI) which occurs secondary malignant gastric tumors. to Gastroduodenal invagination refers to the invagination of a portion of the stomach into the duodenum. GI is a rare occurrence which is generally benign but may rarely occur secondary to gastric carcinomas. radiographic signs Common at gastroduodenal intussusception are foreshortening and narrowing of gastric antrum, covering or telescoping mucosal folds in the antrum or duodenum, prepyloric collar-shaped outpouchings, widening of the pyloric channel, the appearance of duodenal mucosal folds like a coil spring, and expansion of the duodenum with accompanying an intraluminal mass (1,2). The coil spring pattern, which is a characteristic of intestinal intussusception, is not a major feature. It may result from an invagination which arises from the greater curvature of the gastric mass. It may also be as a result of anatomic anomalies and gastric surgeries. A single-case study reported that invagination has no connection with the gastric mass and that it may occur secondary to innervation (3). Nevertheless, there are no typical symptoms in GI to

confirm the preoperative diagnosis. Therefore, the diagnostic evaluation is only dependent on the patients' abdominal signs which should be examined in the presence of a radiologist.

Case Report

A 91-year-old woman is reported, who had presented with the signs of subacute gastrointestinal obstruction. An abdominal CT obtained to evaluate was the gastrointestinal obstruction. The patient suffering had been from nausea. constipation, epigastric pain, and distention last one month. Physical for the examination revealed a palpable mass in the right lower quadrant along with abdominal tenderness. The patient had fecaloid discharge at nasogastric lavage. In direct abdominal graph. the patient presented with air-fluid levels and clinical features of ileus. Relevant laboratory findings were as follows: HGB (11.1), HCT (31.8), MCV (84.5), MCH (30.6), MCHC (35.5), RDW (15.3), PLT (160). The abdominal CT with MDCT visualized the invagination of a portion of the stomach into the duodenum. A gastric mass was detected in the invaginated area. In endoscopic evaluation, no pathology was observed in the stomach, cardia, and



Case Report

International Journal of Basic and Clinical Studies (IJBCS) 2013;2(2): 108-111 Goya C et al.

fundus mucosa. The corpus mucosa showed a ridge surface structure. There was an impression of ulcerovegetan mass in the antrum causing an almost complete obstruction. The invagination of the remaining stomach into the second and third sections of the duodenum and the pylorus was detected (Figure 1,2). Samples were obtained from the mass for biopsy. The biopsy results confirmed the presence of signet ring cell gastric cancer. The patient was discharged since she declined to receive treatment.

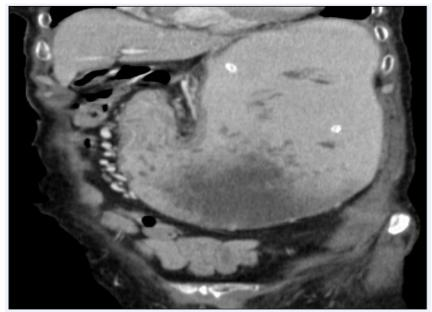

Figure 1. Coronal reformatted abdominal CT shows clear view of the distant areas of stomach

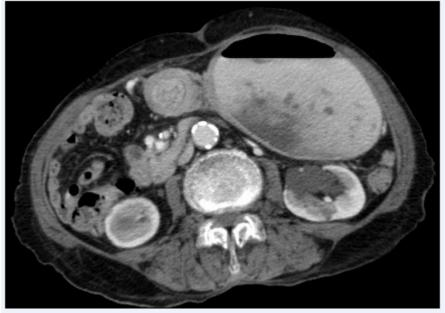

Figure 2. The invagination of the remaining stomach into the duodenum, viewed on axial CT cross-section



International Journal of Basic and Clinical Studies (IJBCS) 2013;2(2): 108-111 Goya C et al.

Discussion

It is a rare case for an invagination to occur secondary to pertinent gastric tumors (4-10). Invagination cases are mostly secondary to benign tumors such as lipomas and inflammatory fibroid polyps (5, 7-9). In the presented case, the GI developed secondary to signet ring cell gastric adenocarcinoma. which was diagnosed on CT and confirmed by endoscopy and biopsy.

GI is mostly caused by benign lesions. Reported lesions include lipoma, adenoma, hyperplastic polyp, leiomyoma, inflammatory fibroid, schwannoma, hamartoma, antral myoepithelioma, and giant Brunner gland hamartoma (11-15). Rarely reported malignant lesions are; gastrointestinal stromal tumor, Menetrier's disease, and adenocarcinoma (4, 6, 16-18). Pyloric stenosis is the most common symptom for GI. Pyloric stenosis in adults is mostly secondary to gastric or duodenal diseases including peptic ulcer or gastric carcinoma.

Adult intussusception is commonly diagnosed with CT, and the intestinal halo of the bowels that are either present or non-present with fat and mesenteric veins is pathognomonic (19, 20). CT is an effective tool both for obtaining information about the location of the lesions and the surrounding organs, and also for characterizing the tumor being examined. Sonography can be efficiently used for invagination, especially in child patients. Adult intussusceptions may cause delayed diagnosis since these cases are highly rare and may yield long-term, intermittent, and nonspecific symptoms. In this report, the use of CT in the diagnosis of adult intussusception due to gastric carcinoma has been described, suggesting that CT is a method of choice for the differential diagnosis of intermittent symptoms of pyloric stenosis including gastroduodenal intussusception in adults.

We conclude that the reporting of this case holds importance in three ways. Firstly, it contributes to the literature of the very few cases gastroduodenal of intussusception reported up to now. Secondly, gastroduodenal a intussusception secondary to a gastric signet ring cell carcinoma has been reported as a rare case, and lastly for the fact that this gastric carcinoma is likely to present gastroduodenal as а intussusception as the initial clinical sign. as was the case in our patient.

References

1.Meyers MA:

Gastroduodenal intussusception. Am J Med Sci. 1967 Sep;254(3):347-56. 2. Choi SH, Han JK, Kim SH, et al: Intussusception in adults: from stomach to rectum.AJR Am J Roentgenol. 2004 Sep;183(3):691-8.

3. Joseph Stein, Bernard B. Perlman, Alexander Povalski: Gastroduodenal Intussusception Radiology September 1958 71:3 412-414.

4. Hoshi K, Takeshita K, Habu H, et al. Polypoid lesion of the stomach prolapsing into the duodenum: report of four cases and a review of literature in Japan. Stomach Intest 1980; 15:1089–1096.

5. Arai O, Nishino H, Satake K, Umeyama K. Transpyloric prolapse of a pedunculated polypoid gastric carcinoma. Gastroenterol Jpn 1990; 25: 249–252.

6. Ishikawa K, Arita T, Shimoda K,
Hagino Y, Kitano S. Carbohydrate antigen
19-9-producing early protruded gastric
carcinoma prolapsing into the duodenal
bulb. Digest Endoscopy 2003; 15:333–337.
7. Lin F, Setya V, Signor W.

Gastroduodenal intussusception secondary to a gastric lipoma: a case report and review of the literature. Am Surg 1992; 58:772–774.

8. Harned RK, Buck JL, Shekitka KM. Inflammatory fibroid polyps of the



International Journal of Basic and Clinical Studies (IJBCS) 2013;2(2): 108-111 Goya C et al.

gastrointestinal tract: radiologic evaluation. Radiology 1992; 182:863-866. 9. Domínguez-Ferreras E, Mármol-Vazquez P, Telegón-Meléndez A. Large inflammatory fibroid poly of the stomach. Eur J Radiol Extra 2005; 55:55-59. 10. Hasler WL, Owyang C. Approach to the patient with gastrointestinal disease. In: Kasper DL, Braunwald E, Fauci AS, et al (eds). Harrison's Principles of Internal Medicine. 16th ed. New York, NY: McGraw-Hill; 2005:1726-1727. 11. Etienne PL, Raoul JL, Bretagne JF et al. Gastroduodenal invagination. Radioendoscopic aspects. Gastroenterol Clin Biol. 1990;14(6-7):589-92. 12. Araki Y, Shiratsuchi M, Yasuda O et al: Gastroduodenal intussusception secondary to a gastric leiomyoma resulting in an ulceration. Endoscopy. 1999 Mar;31(3):S23. 13. Kim DJ, Lee JH, Kim W: Gastroduodenal intussusception resulting from large hyperplastic polyp. J Gastric Cancer. 2012 Sep;12(3):201-4 13. Petersen JM, Felger TS, Goldstein JD: Gastroduodenal intussusception secondary to a giant brunner gland hamartoma.

Gastroenterol Hepatol (N Y). 2008 Jul;4(7):471-3. 14. Ha HK, Shinn KS, Kim IC, Bahk YW: Gastroduodenal intussusception due to a prolapsed gastric adenoma. AJR Am J Roentgenol. 1992 Aug;159(2):432 15. Lichtman S, Hayes G, Stringer DA et al: Chronic intussusception due to antral myoepithelioma. J Pediatr Surg. 1986 Nov:21(11):955-6. 16. Wilson MH, Ayoub F, McGreal P et al: Gastrointestinal stromal tumour presenting as gastroduodenal intussusception. BMJ Case Rep. 2012 Aug 27;2012 17. Eom BW, Ryu KW, Lee JH et al: Gastrogastric intussusception secondary to a gastric carcinoma: Report of a case. Surg Today. 2011 Oct;41(10):1424-7. 18. Juglard R, Rimbot A, Stéphant E et al: Gastroduodenal intussusception complicati ng Menetrier's disease. J Radiol. 2006 Jan;87(1):69-71. 19. Choi SH, Han JK, Kim SH, et al. Intussusception in adults: from stomach to rectum. AJR Am J Roentgenol 2004; 183:691-698. 20. Crowther KS, Wyld L, Yamani Q, Jacob G. Gastroduodenal intussusception of a gastrointestinal stromal tumour. Br J

Radiol 2002; 75:987–989.